



Cytomegalovirus and COVID-19 co-infection: case report

Coinfección por citomegalovirus y COVID-19: caso clínico

Ibzan Jahzeel Salvador-Ibarra,* Nancy Verónica Alva-Arroyo,*
Alejandro Pizaña-Dávila,* Berenice López-González*

*Hospital Ángeles Mocel. Mexico City, Mexico.

ABSTRACT. 5% of patients with severe acute respiratory syndrome (SARS-CoV-2) by coronavirus 2 disease (COVID-19) develop acute respiratory distress syndrome (ARDS) resulting in a high mortality rate. A 36-year-old male patient with a history of renal transplant from a related living donor presented with fever of 39 °C, asthenia, adynamia, myalgias and arthralgias. Polymerase chain reaction (PCR) for (COVID-19) was performed, as well as computerized axial tomography (CAT) of the thorax with a finding of CO-RADS 5, he developed greater respiratory insufficiency requiring invasive mechanical ventilation, cultures were obtained with the result of quantitative PCR/DNAc cytomegalovirus (CMV): 554 copies/mL, valganciclovir 900 mg was started, with the patient presenting adequate evolution until mechanical ventilation was withdrawn. Co-infection by CMV and SARS-CoV-2 at pulmonary level should be clinically suspected in the context of pneumonia in the immunocompromised patient, favoring the correct and timely treatment that allows complete recovery of the patient.

Keywords: Kidney transplantation, cytomegalovirus, COVID-19.

INTRODUCTION

Over the past year it has been reported that 40-50% of severe acute respiratory syndrome type 2 coronavirus (SARS-CoV-2) infections are asymptomatic;^{1,2} those who develop symptoms usually have mild to moderate disease, about 15% develop severe pneumonia requiring hospitalization, and approximately 5% develop septic shock and multiorgan failure resulting in a high mortality rate.^{3,4}

Several studies suggest that the course of coronavirus disease 2019 (COVID-19) may be less favorable in

RESUMEN. De los pacientes con síndrome respiratorio agudo severo (SARS-CoV-2) por enfermedad por coronavirus 2 (COVID-19), 5% desarrollan síndrome de insuficiencia respiratoria aguda (SIRA) que resulta en una alta tasa de mortalidad. Paciente masculino de 36 años de edad, el cual tiene antecedente de trasplante renal de donador vivo relacionado, mostró cuadro clínico de fiebre de 39 °C, astenia, adinamia, posteriormente presentó mialgias, artralgias. Se realizó reacción en cadena de la polimerasa (PCR) para (COVID-19) así como tomografía axial computarizada (TAC) de tórax con hallazgo de CO-RADS 5, desarrolló mayor insuficiencia respiratoria requiriendo ventilación mecánica invasiva; se obtienen cultivos con resultado de PCR/ADNc citomegalovirus (CMV) cuantitativa: 554 copias/mL, se inició valganciclovir 900 mg, el paciente presentó adecuada evolución hasta lograr retiro de ventilación mecánica. La coinfección por CMV y SARS-CoV-2 a nivel pulmonar se debe sospechar clínicamente en el contexto de neumonía del paciente inmunocomprometido, lo que favorece el tratamiento correcto y oportuno que permite la recuperación total del paciente.

Palabras clave: Trasplante de riñón, citomegalovirus, COVID-19.

immunosuppressed patients. A highly vulnerable group appears to be those with renal transplantation, in whom a mortality rate ranging from 20-28% has been reported,⁵⁻⁹ it has also been proposed that some immunosuppressive therapies such as rituximab are associated with severe COVID-19 when compared with other therapies.

We present the clinical case of a man with a renal transplant who, after showing humoral rejection, was treated with rituximab, in whom, in addition to identifying the SARS-CoV-2 virus, co-infection with cytomegalovirus (CMV) was confirmed, one of the most frequent opportunistic viral pathogens in kidney transplantation. We consider that the success in the treatment of this case lies in the clinical suspicion and identification of the second agent in bronchioloalveolar lavage.

CLINICAL CASE

A 36-year-old man with a history of related living donor renal transplantation (2003) for bilateral renal hypoplasia presented humoral rejection in November

Correspondence:

Ibzan Jahzeel Salvador-Ibarra, MD
Hospital Ángeles Mocel. Mexico City, Mexico.

E-mail: ibzjah@gmail.com

Received: VII-18-2021; accepted: XI-30-2021.

How to cite: Salvador-Ibarra IJ, Alva-Arroyo NV, Pizaña-Dávila A, López-González B. Cytomegalovirus and COVID-19 co-infection: case report. *Neumol Cir Torax.* 2022; 81 (1): 57-60.

2021 and required immunosuppressive management with rituximab, to later receive mycophenolate, prednisone and tacrolimus, conditioning hematologic toxicity and severe immunosuppression. He also suffers from secondary systemic arterial hypertension, in treatment with calcium antagonist and angiotensin II converting enzyme inhibitor. He was admitted for a clinical picture of four days of evolution characterized by fever of 39 °C, dysgeusia, anosmia, cough, myalgias and arthralgias, accompanied by progressive dyspnea up to modified Medical Research Council (mMRC) 4 and pulse oximetry saturation (SpO_2) of 88%. On admission to the emergency room he had blood pressure: 105/65 mmHg, heart rate: 85 bpm, respiratory rate: 29 rpm, temperature: 36.7 °C, SpO_2 : 87%, arterial blood gas (ABG) arterial oxygen pressure (PaO_2): 57.6 mmHg, arterial carbon dioxide pressure (PaCO_2): 36.6 mmHg, pH: 7.43, arterial oxygen pressure/inspired oxygen fraction index ($\text{PaO}_2/\text{FiO}_2$): 274 mmHg. Chest computed tomography scan confirmed the presence of ground glass areas of random distribution both peripherally and centrally affecting more than 60% of the lung parenchyma (Figure 1A and 1B), and also revealed pancytopenia. Polymerase chain reaction retrotranscriptase (PCR-RT) test for SARS-CoV-2 in nasopharyngeal exudate was positive. Supportive treatment, dexamethasone 6 mg every 24 hours and prophylactic anticoagulation with enoxaparin was initiated. However, 24 hours after hospital admission he developed severe acute respiratory failure syndrome ($\text{PaO}_2/\text{FiO}_2$: 49.4 mmHg) and septic shock. A second simple chest computed tomography scan was performed,

which showed significant extension of the pneumonia (Figures 1C, 1D and 2), so he was admitted to the intensive care unit (ICU) for advanced airway management and assisted mechanical ventilation. Due to clinical and radiological deterioration and because he was a patient with hematologic toxicity due to immunosuppressants, bronchioloalveolar lavage was performed and CMV was identified by polymerase chain reaction/ complementary deoxyribonucleic acid (PCR/cDNA) for cytomegalovirus: 554 copies/mL. The patient's clinical course was torpid, requiring vasoactive amines and renal function replacement therapy. However, after the administration of valganciclovir 900 mg every 24 hours for 21 days, together with the rest of the treatment, the evolution was favorable. Percutaneous tracheostomy was performed due to muscle weakness and prolonged mechanical ventilation; mechanical ventilation was withdrawn after 26 days of stay in ICU, and renal function was recovered, which allowed suspending renal function replacement therapy. The patient was discharged from the hospital five days later with supplemental oxygen 2 L/minute and physical and respiratory rehabilitation. Swallowing test and endoscopic revision of the airway were performed 10 days after discharge, in which malacia and stenosis were ruled out, and the tracheostomy tube was removed.

DISCUSSION

Cytomegalovirus (CMV) is a human virus of the family Herpesviridae, a β -Herpesvirus (HHV) like HHV-6 and

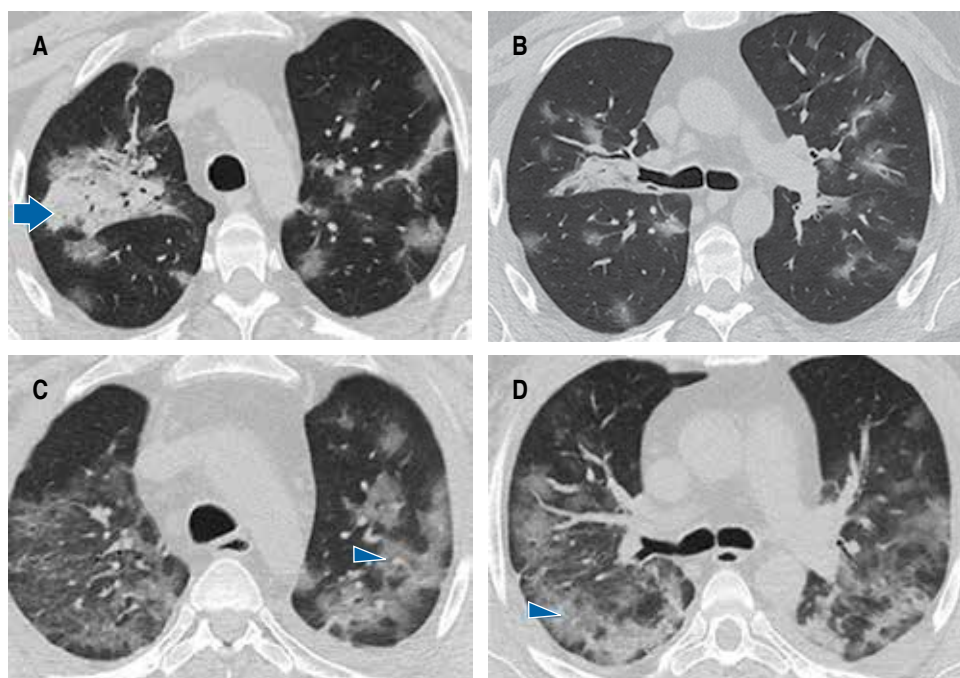

Figure 1:

- A)** Chest plain tomography, pulmonary window showing areas of attenuation in ground glass predominantly peribronchovascular and subpleural. Consolidation in the right upper lobe (arrow). **B)** Bilateral ground glass images are observed. **C)** Progression of frosted glass lesions, ground glass images and consolidation in left lung parenchyma (arrow head). **D)** Frosted glass images with consolidation in right lung parenchyma (arrow head).



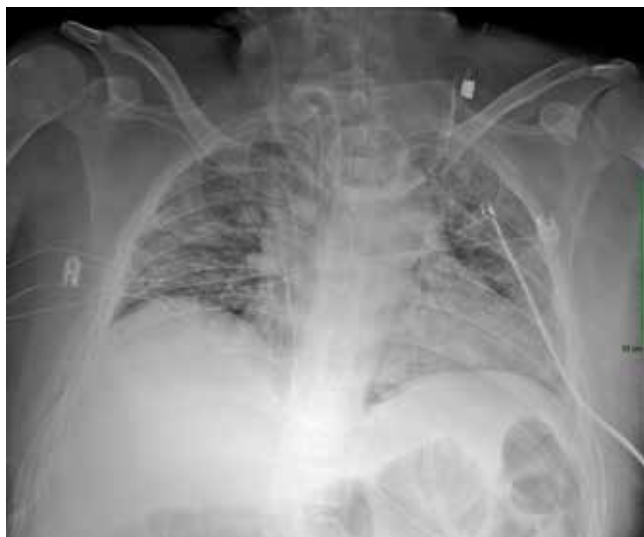

Figure 2: Portable chest X-ray, progression of disseminated bilateral pulmonary infiltrates is observed.

HHV-7.¹⁰ First infection occurs in childhood and the seroprevalence is 70-90% of the adult population.¹¹ After the first infection, the presence of the virus can be identified in subpopulations of CD34+ myeloid progenitors as well as in CD14+ monocytes, dendritic cells and megakaryocytes.^{12,13} In situations of immunosuppression, such as solid organ transplantation, CMV infection can occur as a primo-infection or as a reactivation after a long latency period.^{13,14}

In the case presented, diagnosis and follow-up of cytomegalovirus infection was performed with PCR/cDNA testing of bronchioloalveolar lavage specimen, which is the gold standard, and treatment with 900 mg of valganciclovir every 24 hours (O) prophylactically was decided. At present, there is little information on CMV and SARS-CoV-2 coinfection. Amaral *et al* reported a case of SARS-CoV-2 infection and invasive CMV colitis successfully treated.¹⁵

CMV co-infection in patients with COVID-19 increases morbidity and mortality, as CMV reactivation can occur at any time, but is much more likely in the context of graft rejection, severe immunosuppression secondary to graft treatment, with special interest in the use of rituximab, in addition to the patient's critical condition already established by SARS-CoV-2 infection.

CONCLUSION

To our knowledge, this is the second described case of this co-infection at pulmonary level, so we report our experience, where the co-infection by CMV and SARS-CoV-2 at pulmonary level could be performed

thanks to the high clinical suspicion in the context of pneumonia of the immunocompromised patient with a history of humoral rejection, in whom the decision to perform bronchioloalveolar lavage allowed a complete etiological diagnosis, facilitating the correct and timely treatment that made possible the complete recovery of the patient.

REFERENCES

1. Huang C, Wang Y, Li X, Ren L, Zhao J, Hu Y, *et al*. Clinical features of patients infected with 2019 novel coronavirus in Wuhan, China. *Lancet*. 2020;395(10223):497-506. Doi: 10.1016/S0140-6736(20)30183-5
2. World Health Organization. Coronavirus disease (COVID-19) events as they happen. WHO. 2020. Available in: <https://www.who.int/emergencies/diseases/novel-coronavirus-2019/events-as-they-happen>
3. Aggarwal S, Garcia-Telles N, Aggarwal G, Lavie C, Lippi G, Henry BM. Clinical features, laboratory characteristics, and outcomes of patients hospitalized with coronavirus disease 2019 (COVID-19): Early report from the United States. *Diagnosis (Berl)*. 2020;7(2):91-96. Doi: 10.1515/dx-2020-0046
4. Alberici F, Delbarba E, Manenti C, Econimo L, Valerio F, Pola A, *et al*. A single center observational study of the clinical characteristics and short-term outcome of 20 kidney transplant patients admitted for SARS-CoV2 pneumonia. *Kidney Int*. 2020;97(6):1083-1088. Doi: 10.1016/j.kint.2020.04.002
5. Akalin E, Azzi Y, Bartash R, Seethamraju H, Parides M, Hemmige V, *et al*. Covid-19 and kidney transplantation. *N Engl J Med*. 2020;382:2475-2477. Doi: 10.1056/NEJMc2011117
6. Columbia University Kidney Transplant Program. Early description of coronavirus 2019 disease in kidney transplant recipients in New York. *J Am Soc Nephrol*. 2020;31(6):1150-1156. Doi: 10.1681/ASN.2020030375
7. Banerjee D, Popoola J, Shah S, Ster IC, Quan V, Phanish M. COVID-19 infection in kidney transplant recipients. *Kidney Int*. 2020;97(6):1076-1082. Doi: 10.1016/j.kint.2020.03.018
8. Coates PT, Wong G, Drueke T, Rovin B, Ronco P. Associate editors, for the Entire Editorial Team. Early experience with COVID-19 in kidney transplantation. *Kidney Int*. 2020;97(6):1074-1075. Doi: 10.1016/j.kint.2020.04.001
9. Fernández-Ruiz M, Andrés A, Loinaz C, Delgado JF, López-Medrano F, San Juan R, *et al*. COVID-19 in solid organ transplant recipients: a single-center case series from Spain. *Am J Transplant*. 2020;20(7):1849-1858. Doi: 10.1111/ajt.15929
10. Pass FR. Epidemiology and transmission of cytomegalovirus. *J Infect Dis*. 1985;152(2):243-248. Doi: 10.1093/infdis/152.2.243
11. Kasiske BL, Zeier MG, Chapman JR, Craig JC, Ekberg H, Garvey CA, *et al*. Kidney disease: Improving Global Outcomes. KDIGO clinical practice guideline for the care of kidney transplant recipients: a summary. *Kidney Int*. 2010;77(4):299-311. Doi: 10.1038/ki.2009.377
12. Paya CV. Prevention of cytomegalovirus disease in recipients of solid-organ transplants. *Clin Infect Dis*. 2001;32(4):596-603. Doi: 10.1086/318724

13. Kotton CN, Fishman JA. Viral infection in the renal transplant recipients. *J Am Soc Nephrol*. 2005;16(6):1758-1774. Doi: 10.1681/ASN.2004121113
14. Helanterä I, Koskinen P, Tornroth T, Loginov R, Gronhagen-Riska C, Lautenschlager I. The impact of cytomegalovirus infections and acute rejection episodes on the development of vascular changes in 6-month protocol biopsy specimens of cadaveric kidney allograft recipients. *Transplantation*. 2003;75(11):1858-1864. Doi: 10.1097/01.TP.0000064709.20841.E1
15. Amaral P, Ferreira B, Roll S, Neves P, Pivetta L, Mohrbacher S, et al. COVID-19 and cytomegalovirus co-infection: a challenging case of a critically ill Patient with gastrointestinal symptoms. *Eur J Case Rep Intern Med*. 2020;7(10):001911. Doi: 10.12890/2020_001911

Conflict of interests: The authors declare that they have no conflict of interests.