



Clinical and chest imaging characteristic in patients with COVID-19 in a hospital from Tegucigalpa, Honduras

Características clínicas y de imagen de tórax en pacientes con COVID-19 en un hospital de Tegucigalpa, Honduras

Sandra Cárcamo,* Walter Pacheco,^{‡§} Glenda Ortiz,^{§,*} María Félix Rivera*

*Universidad Nacional Autónoma de Honduras; †Hospital María de Especialidades Pediátricas;

‡Instituto Hondureño de Seguridad Social.

ABSTRACT. Introduction: the role of imaging resources for the characterization of the spectrum of radiological manifestations, through standardized language and structured reports, serves as a guide for treatment and therapy in COVID-19 patients. **Purpose:** to determine the clinical-imaging characteristics in the chest tomography in patients with COVID-19 at the Hospital María de Especialidades Pediátricas. **Material and methods:** observational, cross-sectional study, with an analytical component, carried out at the Hospital María de Especialidades Pediátricas, April 2020-April 2021. All data were obtained from clinical records and digital image archive, 149 patients met the case definition. The inclusion criteria were: confirmed or probable COVID-19 patients 18 years or older who were hospitalized and underwent RT-PCR or antigen tests and HRCT. On the other hand, three scales were used to objectify affection, severity and degree of suspicion for the prediction of COVID-19 by computerized tomography (CT). **Results:** the most affected population where female, the most frequent age range was between 40-59 years, (mean of 56) with comorbidities such as hypertension, obesity and diabetes or prediabetes. Most of the patients presented in a chronic or advanced phase of the disease, the following patterns were found the most frequently; cobblestone (80.5%), pleuroparenchymal bands (79.5%) and ground glass pattern (73.8%). There is a strong correlation between the predominant pulmonary patterns and the tomographic evolution phase (Pearson's correlation coefficient 0.65). **Conclusion:** computerized tomography is a very valuable tool for diagnosing COVID-19 infection, both in the initial assessment of lung involvement and for its follow-up.

Keywords: COVID-19, chest tomography, pulmonary patterns, CORADS RSNA.

RESUMEN. Introducción: el papel de los recursos de imagen para la caracterización del espectro de manifestaciones radiológicas mediante un lenguaje estandarizado e informes estructurados sirve de guía para el tratamiento y terapia en pacientes COVID-19. **Propósito:** determinar las características clínicas imagenológicas en la tomografía de tórax en pacientes con COVID-19, Hospital María de Especialidades Pediátricas. **Material y métodos:** estudio observacional, transversal, con componente analítico, realizado en el Hospital María de Especialidades Pediátricas de abril de 2020 a abril de 2021. Todos los datos fueron obtenidos de expedientes clínicos y archivo digital de imágenes, 149 pacientes cumplían con la definición de caso. Los criterios de inclusión fueron: pacientes confirmados o probables por COVID-19 mayores de 18 años que fueron hospitalizados, a quienes se les realizó prueba PCR-RT o antígenos y tomografía de tórax AR. Se utilizaron tres escalas para objetivar afectación severidad y grado de sospecha para predicción de COVID-19 por tomografía computarizada (TC). **Resultados:** los más afectadas fueron del sexo femenino, rango de edad más frecuente fue entre 40-59 años, (media de 56), con comorbilidades como hipertensión, obesidad y diabetes/prediabetes. La mayoría de los pacientes se presentaron en una fase crónica/avanzada de la enfermedad, encontrando con mayor frecuencia los siguientes patrones: empedrado (80.5%), bandas pleuroparenquimales (79.5%) y patrón en vidrio deslustrado (73.8%). Existe una correlación fuerte entre los patrones pulmonares predominantes y fase de evolución tomográfica (coeficiente de correlación de Pearson 0.65). **Conclusión:** la TC de tórax es útil para diagnosticar la infección por COVID-19 tanto en la valoración inicial de la afectación pulmonar y seguimiento.

Palabras clave: COVID-19, tomografía de tórax, patrones pulmonares, CORADS RSNA.

Correspondence:

Sandra Cárcamo, MD

Universidad Nacional Autónoma de Honduras.

E-mail: sandriscarcamo87@gmail.com

Received: 11-12-2022; accepted: 01-07-2022.

How to cite: Cárcamo S, Pacheco W, Ortiz G, Rivera MF. Clinical and chest imaging characteristic in patients with COVID-19 in a hospital from Tegucigalpa, Honduras. Neumol Cir Torax. 2022; 81 (3): 165-170. <https://dx.doi.org/10.35366/111086>

INTRODUCTION

The pandemic generated by the new coronavirus (COVID-19) since its initial emergence in late December 2019 in Wuhan City, China, has left 5.65 million deaths worldwide.¹

The Hospital María de Especialidades Pediátricas is a national referral hospital that provides care for children under 18 years of age; however, due to the global

emergency it joined the national hospital network for the care of patients with COVID-19. The World Health Organization (WHO) has a definition of a COVID-19 case, according to clinical manifestations and laboratory tests, suggested as follows: «confirmed case» person with reverse transcriptase polymerase chain reaction-reverse transcriptase (RT-PCR) test result positive for COVID-19, independent of signs and symptoms; «suspected case» patient with acute respiratory illness (fever and at least one symptom or sign of respiratory illness such as cough or dyspnea) and history of travel or residence in localities with reported community transmission during the 14 days prior to the onset of signs and symptoms. Also probable case: a suspected patient whose PCR-RT result is inconclusive or a suspected patient for whom laboratory testing could not be performed for any reason. In Honduras, the Ministry of Health approved the use of the antigen test for confirmation of COVID-19 according to the recommendations of the Pan American Health Organization (PAHO) and the Center for Communicable Diseases (CDC).^{2,3}

This infection can present as mild, moderate or severe disease, including severe pneumonia, acute respiratory distress syndrome (ARDS), sepsis and septic shock, even leading to death.⁴

Computed tomography (CT) is considered the routine modality for the diagnosis, management and follow-up care of patients with COVID-19 pneumonia. It can aid in the early detection of pulmonary abnormalities for screening patients with suspected disease, especially patients with an initial negative RT-PCR screening result.⁵⁻⁷

By means of universal scales such as the Total Severity Score (TSS) and the Pulmonary Tomographic Assessment Tomographic Assessment Pulmonary Score System adapted to segmental involvement (PATPAS), a scale applied at the national level with which it is possible to know what percentage of the lung is affected by tomography.

The apropos of the study was to determine the clinical imaging features on chest CT in adult patients with COVID-19 at Hospital María de Especialidades Pediátricas, from April 2020 to April 2021.

MATERIAL AND METHODS

Observational, cross-sectional study, with analytical component, conducted at the Hospital María de Especialidades Pediátricas from April 2020 to April 2021 located in the city of Tegucigalpa. There was a total population of 1,730 hospitalized patients, of which only 461 underwent institutional tomography, the sample was 149 patients who met the case definition.

Inclusion criteria were confirmed or probable COVID-19 patients older than 18 years who were hospitalized and underwent PCR-RT or antigen testing

and high-resolution (HR) chest CT on the GE lightspeed 64-slice facility CT scanner.

Procedure

The files of radiological studies and clinical records of patients admitted with a confirmed or probable diagnosis of COVID-19 who underwent tomography were reviewed, taking into account only those patients who presented tomographic findings typical of COVID-19, and then reevaluated together with the radiologist with four years of experience.

The findings were classified as follows: central (predominantly in the inner two thirds of the lung), peripheral (predominantly in the outer third of the lung) central and peripheral (in multiple lung segments) according to the European Society of Radiology and patchy distribution was added.⁸

To measure the degree of lung involvement by CT, the TSS was used, estimating the percentage of involvement in each lobe by the following score: 0 (none), 1 (affecting less than 5% of the lobe), 2 (affecting 5-25% of the lobe), 3 (affecting 26-49% of the lobe), 4 (affecting 50-75% of the lobe) or 5 (affecting more than 75% of the lobe). The CT score was obtained by summing the scores of the five lobes, for each patient the CT score was in the range of 0 to 25.⁹

In addition, two scales were applied to estimate the severity and suspicion of COVID-19: PATPAS of the Honduran Association of Radiology and Imaging (AHRI), and the Reporting and Data System for COVID-19 (CO-RADS) of the Radiological Society of North America (RSNA), respectively.¹⁰

PATPAS system: a five-point score was applied for each lung segment (0% no involvement, 25% mild, 25-50% moderate, 50-75% severe and more than 75% severe). CO-RADS provides a standardized system and evaluation scheme that simplifies reporting with a five-point scale of suspicion for lung involvement by COVID-19 on chest CT. CO-RADS 0: scans that are incomplete or of insufficient quality. CO-RADS 1: very low level of suspicion of lung involvement. CO-RADS 2: low level of suspicion of pulmonary involvement. CO-RADS 3: indeterminate findings of pulmonary involvement. CO-RADS 4: high level of suspicion of lung involvement by COVID-19 based on CT findings that are typical. CO-RADS 5: implies a very high level of suspicion of lung involvement based on typical CT findings. CO-RADS 6: was introduced to indicate COVID-19 proven by a positive RT-PCR test.^{11,12}

Statistical analysis: univariate statistical analysis was performed (for qualitative variables; frequencies, proportions, 95% confidence intervals) and quantitative variables; means, mode, median, standard deviation. For bivariate analysis, Pearson correlation tests were used to

see if the differences were statistically significant between the predominant pattern - evolutionary phase and the predominant pattern - disease severity variables.

The statistical programs used were SPSS, EPI INFO 7.2 and Excel for Windows.

RESULTS

We evaluated 149 patients (77 women) with the most frequent age range between 40-59 years of COVID-19 patients, with a mean of 56 years. The most frequently found antecedents were hypertension (69 [46.3%]), obesity (49 [32.9%]) and diabetes/prediabetes (23 [15.4%]). Clinical manifestations at admission were dyspnea (132 [93.3%]), fever/febrile (124 [83.2%]) and cough (109 [73.2%]) (Table 1).

Patients were hospitalized between a most frequent range of one to seven days with a mean interval of 1.5 (0.643 standard deviation), of which 28 (18.8%) were admitted to ICU (intensive care unit), deceased patients were 17 [11.4%].

During the tomographic evaluation, the most frequent pulmonary patterns were: cobblestone pattern (120 [80.5%]), pleuroparenchymal bands (118 [79.2%]) and ground glass pattern (110 [73.8%]), reticular pattern (82 [55%]), and in lower percentage vascular dilatation (56 [37.6%]) and consolidated pattern (52 [34.9%]) (Figures 1 to 4).

Regarding the phases found, the resorption phase was observed most frequently (69 [46.3%]) followed by the peak phase (40 [26.8%]) (Table 2).

Each patient was found to have five of five lung lobes affected, 144 (96.6%), with a total percentage of involvement of 26-49%, (96 [62.4%]); the most characteristic distribution of lung involvement was central and peripheral (86 [57.7%]), and without segment predominance (86/57.7%) followed by localization in posterior segments (59/39.6%), all with statistical significance ($p < 0.05$). The PATPAS severity score presented by the patients was moderate (93 of 149 patients [62.4%]).

Eighty-six patients were identified with positive laboratory tests by PCR-RT, which were included within the CORADS 6 category (cases already confirmed by laboratory plus typical finding by CT), in addition patients confirmed by antigen test were included, thus adding up to a total of 143 out of 149 (93%); only six patients had a negative laboratory test by PCR-RT and antigen, which were categorized as CORADS 5 with very high suspicion of presenting the disease by typical findings by CT AR ($p < 0.05$).

The Pearson correlation (0.65) obtained with a null probability (0%) of being random allows us to conclude that there is a high positive correlation between the predominant pulmonary patterns and the phase of tomographic evolution.

Table 1: Epidemiological-clinical characteristics in patients with COVID-19. N = 149.

General data	n (%)	p (χ^2)
Gender		
Female	77 (51.7)	0.000
Male	72 (48.3)	
Median age 56 years		0.000*
20-39	25 (16.8)	
40-59	64 (43.0)	
60-79	47 (31.5)	
80 years and more	13 (8.7)	
Procedence		
Tegucigalpa, Francisco Morazán	149 (100.0)	
Pathological antecedents		
Hypertension	69 (46.3)	0.066
Obesity	49 (32.9)	0.514
Diabetes mellitus/prediabetes	23 (15.4)	
Heart disease	11 (7.4)	0.145
Asthma	10 (6.7)	0.559
Alcoholism and smoking	7 (4.7)	0.034
Neoplasia	2 (1.3)	0.388
COPD	2 (1.3)	0.388
Nephropathy	1 (0.7)	0.624
Other antecedents		
Hypothyroidism	11 (7.4)	0.004
Clinical manifestations		
Dyspnea	139 (93.3)	0.441
Febrile fever	124 (83.2)	0.306
Cough	109 (73.2)	0.427
Myalgia	36 (24.2)	0.059
Headache	33 (22.1)	0.196
Arthralgia	31 (20.8)	0.118
Anosmia	25 (16.8)	0.476
Ageusia	22 (14.8)	0.276
Odynophagia	22 (14.8)	0.063
Other symptoms		
Diarrhea	17 (11.4)	0.000
Rhinorrhea	19 (12.8)	0.000

* Values obtained for Student's t.

Source: data obtained from the archive of the Hospital María de Especialidades Pediátricas

DISCUSSION

A study conducted in Colombia by Marrin Sanchez stated that this disease occurs more frequently in the male sex at a mean age of 65.75 ± 18.1 . In this study the female sex was more frequent and the age ranged between 40-59 years of age with a mean of 56 years. However, a study carried out by PAHO states that the incidence between 40-59 years of age is equal in both sexes, and as age increases, it is more frequent in men.^{13,14}

The most frequently found personal pathologic antecedents were hypertension, obesity and diabetes/

prediabetes (similar to the study by Peña *et al.* where hypertension ranked first), as well as that presented by Murrieta *et al.* where patients showed to have two or more comorbidities.^{15,16}

In our study, the initial clinical manifestations that prevailed were dyspnea (132 [93.3%]), fever/febrile fever (124 [83.2%]) and cough (109 [73.2%]), a finding similar to that of Song *et al.* observing fever (49 of 51, 96%) and cough (24 of 51, 47%) among the most frequent symptoms, as well as a retrospective study in patients hospitalized in the ICU, where

they reported that the most common initial symptoms were fever (92%), cough (68%) and dyspnea (49%).^{17,18}

It is noteworthy that most of the patients in this research presented in a chronic/advanced phase of the disease, finding as predominant patterns the cobblestone (120/149; 80.5%), pleuroparenchymal bands (118/149; 79.5%) and in third place ground-glass pattern (110/149; 73.8%), without identifying any case with findings of atoll, pneumothorax or twinning tree, other studies do report ground glass opacities as the predominant finding followed by the consolidation

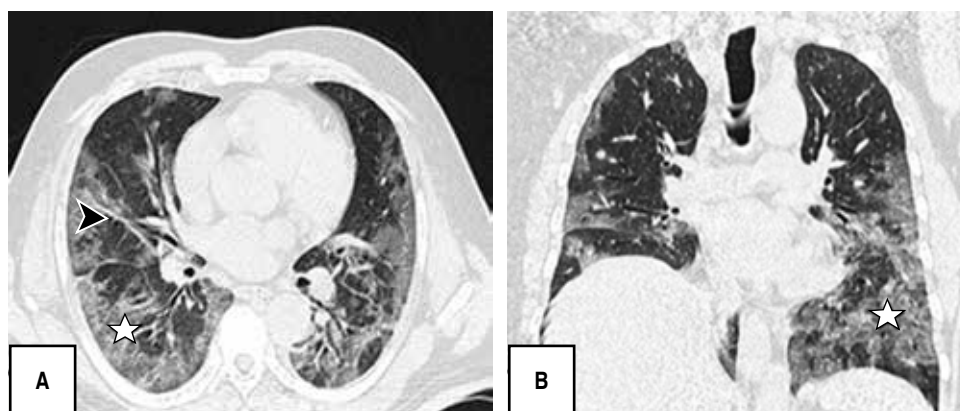

Figure 1:

A-B) Shows cobblestone pattern (star) characterized by areas of thickening of interlobular septa with areas of ground glass distributed bilaterally and peripherally, associated vascular dilatation (arrowhead).

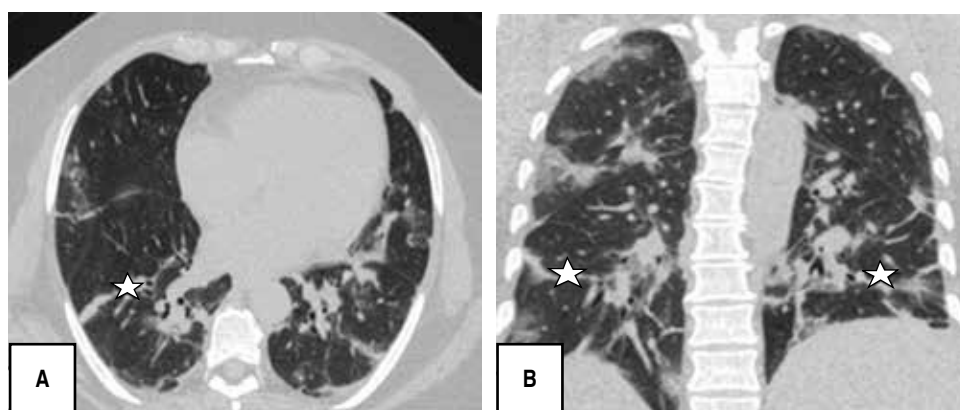

Figure 2:

A-B) Bilateral pleuroparenchymal bands are identified (star) with scanty areas in depuritized glass distributed centrally and peripherally predominantly in the posterior basal segments.

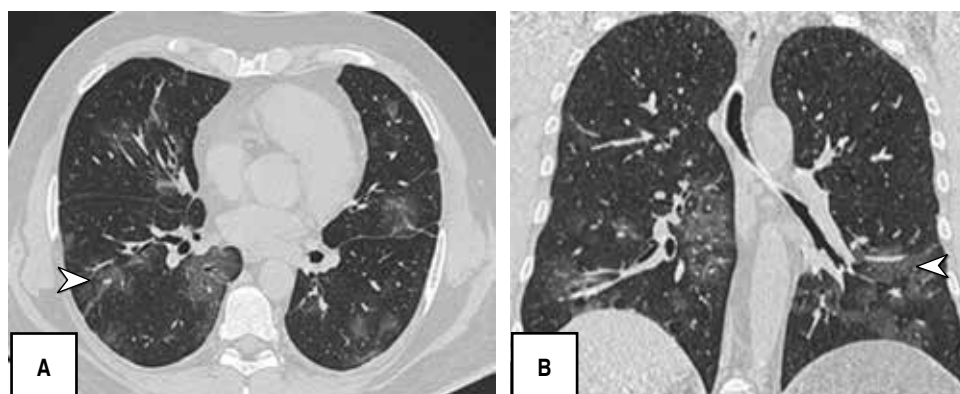

Figure 3:

(A-B) Showing ground glass opacities with patchy distribution in both lung fields (arrowhead).

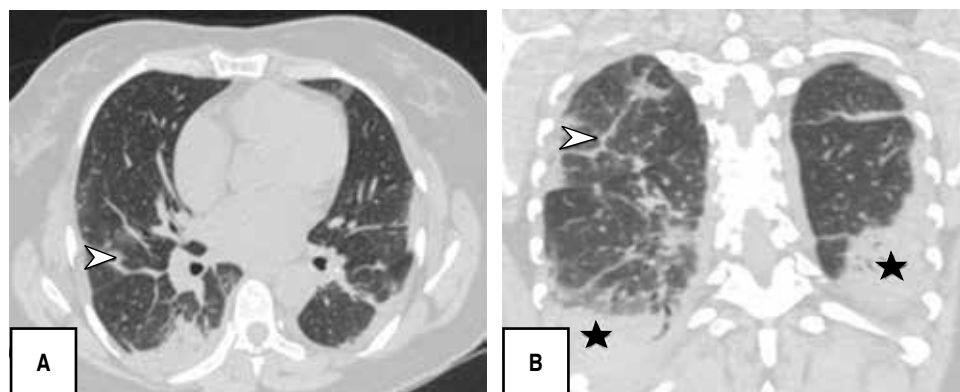

**Figure 4:**

A-B) Shows peripheral pulmonary consolidation (star) predominating in the lung bases with air bronchogram inside and pleuroparenchymal bands protruding in the uppermost segments (arrowhead).

Table 2: Lung patterns by AR tomography in patients with COVID-19. N = 149.

Tomographic patterns	n (%)	χ^2	p
Tarnished glass pattern	110 (73.8)	0.017	0.521
Consolidated pattern	52 (34.9)	1.581	0.140
Cobblestone pattern	120 (80.5)	0.221	0.395
Reticular pattern	82 (55.0)	1.170	0.181
Pleuroparenchymal bands	118 (79.2)	0.958	0.219
Bronchial thickening	10 (6.7)	0.263	0.441
Vascular dilatation	56 (37.6)	4.460	0.025
Pleural effusion	10 (6.7)	1.413	0.200
Adenopathies	10 (6.7)	3.477	0.057
Atelectasis	44 (29.5)	0.294	0.359
Others (granuloma)	22 (14.7)	15.549	0.000
CT disease stage			
Initial	11 (7.4)	7.152	0.004
Progressive	29 (19.4)	21.682	0.000
Peak	40 (26.9)	32.925	0.000
Resorption	69 (46.3)	77.384	0.000

CT = computed tomography. HR = high resolution.

Source: data obtained from the archive of the Hospital María de Especialidades Pediátricas.

pattern and in this regard pleural effusion, pericardial effusion, lymphadenopathy, cavitation, the reverse halo or atoll sign and pneumothorax are rare, but can be observed with the progression of the disease.¹⁹⁻²¹

Segmental involvement was without predominance and with a central and peripheral distribution in equal percentage with 57.7%, different to that published by Pan F *et al.*, where the lower lobes were more likely to be involved and in general, the subpleural distribution of lesions was more frequent than central lung lesions.²²

Soriano *et al.* reported that the presence of ground-glass opacities, reticular pattern, cobblestone pattern, subpleural lines, pleural thickening and fibrosis were more frequently found in the intermediate/progressive phase, especially in the advanced phase; similarly we observed a significant correlation (Pearson's index of 0.65) between the predominant pattern and the progressive phase of the

disease.²³ The CT scores of the progressive stage group were significantly higher than those of the early stage group; however, in this study there was no statistical significance between CT pattern and severity score.

CONCLUSIONS

Recognizing the evolutionary phases of COVID-19 disease will help us to provide adequate follow-up and to know the patient's prognosis, for which the chest tomography complemented with the PCR-RT laboratory test is the diagnostic basis when undertaking the management.

The Hospital María de Especialidades Pediátricas as a national reference hospital during the pandemic did a great job, assisting adults with COVID-19 in the face of a national problem, thus obtaining complete and valuable information for the present study.

The study was limited in some deceased patients because the laboratory test was not presented in the file, since it was necessary even if it was negative or positive.

REFERENCES

- COVID-19 Data repository by the center for systems science and engineering (CSSE) at Johns Hopkins University. [Internet] (Access date 5 January 2022) Available in: <https://www.arcgis.com/apps/opsdashboard/index.html#/bda7594740fd40299423467b48e9ecf6>
- Liang HBW. Report of the WHO-China Joint Mission on Coronavirus Disease 2019 (COVID-19). [Internet] (Access date 15 May 2021) Available in: <https://www.who.int/docs/default-source/coronaviruse/who-china-joint-mission-on-covid-19-final-report.pdf>
- Secretaría de Salud, Honduras. Lineamientos para el uso de la prueba rápida de detección de antígenos para la COVID-19 resolución No. 33 DGN- DEC19-21:2020 del 6 de noviembre del 2020. [Internet] (Access date 10 August 2021) Available in: <http://www.salud.gob.hn/site/index.php/component/edocman/sesal/lineamientos-para-el-uso-de-las-pruebas-rapidas-de-deteccion-de-antigeno-para-covid-19-2>
- Sánchez-Oro R, Torres Nuez J, Martínez-Sanz G. La radiología en el diagnóstico de la neumonía por SARS-CoV-2(COVID-19) Hallazgos radiológicos para el diagnóstico de neumonía por SARS-COV-2 (COVID-19) Med Clin (Barc). 2020;155(1):36-40. Available in: www.elsevier.es/medicinaclinica.
- Huang Z, Zhao S, Li Z, Chen W, Zhao L, Deng L, et al. La batalla contra la enfermedad del coronavirus 2019 (COVID-19): manejo de emergencia y control de infecciones en un departamento de radiología. J Am Coll Radiol. 2020;17: e29-e36. Available in: <https://doi.org/10.1016/j.jacr.2020.05.006>
- Zhao W, Zhong Z, Xie X, Yu Q, Liu J. Relation Between Chest CT Findings and clinical conditions of coronavirus disease (COVID-19) pneumonia: a multicenter study. AJR Am J Roentgenol. 2020;214(5):1072-1077. Available in: doi.org/10.2214/AJR.20.22976
- Thwaites R. COVID-19: lessons from SARS and MERS. Eur J Immunol. 2020;50:308-316. Available in: https://www.researchgate.net/publication/339539072_COVID19_Lessons_from_SARS_and_MERS
- Zhou Z, Guo D, Li C, Fang Z, Chen L, Yang R, et al. Coronavirus disease 2019: initial chest CT findings. Eur Radiol. 2020;30:4398-4406. Available in: <https://doi.org/10.1007/s00330-020-06816-7>
- Rubin G, Ryerson C, Haramat L, Sverzellati N, Kanne J, Raouf S, et al. The role of chest imaging in patient management during the COVID-19 pandemic: a multinational consensus statement from the Fleischner society. Radiology. 2020;296:172-180. Available in: <https://doi.org/10.1148/radiol.2020201365>
- Asociación Hondureña de radiología e imagen. Protocolo básico de diagnóstico por imágenes, protección y atención a pacientes en el área de Radiodiagnóstico ante sospecha de COVID-19. [Internet]; 2020 [Access date 6 June 2021]. Available in: <https://www.congresoca2021.com/covid-19>
- Simpson S, Kay F, Abbara S, Bhalla S, Chung J, Chung M, et al. Radiological Society of North America Expert Consensus Document on Reporting Chest CT Findings Related to COVID-19: Endorsed by the Society of Thoracic Radiology, the American College of Radiology, and RSNA. Radiology: Cardiothoracic Imaging. 2020;2(2):200152. Available in: <https://doi.org/10.1148/ryct.2020200152>
- Prokop M, Everdingen W, Vellinga T, Ufford H, Stoger L, Beenen L, et al. CO-RADS: a categorical CT assessment scheme for patients suspected of having COVID-19-definition and evaluation. Radiology. 2020;296(2):E97-E104. Available in: <https://doi.org/10.1148/radiol.2020201473>
- Marín-Sánchez A. Características clínicas básicas en los primeros 100 casos fatales de COVID-19 en Colombia. Rev Panam Salud Publica. 2020;44:87. Available in: <https://doi.org/10.26633/RPSP.2020.87>
- Equipo del Sistema de Gestión de Incidentes (IMST) / Oficina de Equidad, Género y Diversidad Cultural (EGC) diferencias por razones de sexo en relación con la pandemia de covid-19 en la región de las Américas de enero del 2020 a enero del 2021 OPS [Internet] [Access date 25 June 2021] Available in: <https://www.paho.org/file>
- Peña Y, Domínguez B, Gómez K, Garrido D, Labrada A. Caracterización clínica epidemiológica de pacientes sospechosos y positivos a la COVID-19 en Puerto Padre MEDISAN. 2020;24(5): 778-793. Available in: <http://www.redalyc.org/articulo.oa?id=368464850002>
- Murrieta-Peralta E, Chischistz-Condey AP, Holguin-Andrade KI, Cadena-Fernández A, Cervantes-Flores HA, Ramírez-Landero J, et al. Correlación del índice de severidad por tomografía y pronóstico de pacientes con neumonía por COVID-19. Neumol Cir Torax. 2021;80(1):19-28. doi: 10.35366/99450
- Song F, Shi N, Shan F, Zhang Z, Shen J, Lu H, Ling Y, Jiang Y, Shi Y. Emerging 2019 Novel Coronavirus (2019-nCoV) Pneumonia. Radiology. 2020;297(3):E346. Available in: <https://doi.org/10.1148/radiol.2020200274>
- Wu G, Zhou S. A comparison of radiographic features between non-survivors and survivors from ICU. Eur J Radiol Open. 2021;8:100338. Available in: <https://doi.org/10.1016/j.ejro.2021.100338>
- Ng MY, Lee EYP, Yang J, Yang F, Li X, Wang H, et al. Imaging Profile of the COVID-19 infection: radiologic findings and literature review. Radiol Cardiothorac Imaging. 2020;2(1):e200034. doi: 10.1148/ryct.2020200034
- Salehi S, Abedi A, Balakrishnan S, Gholamrezanezhad A. Coronavirus disease 2019 (COVID-19): a systematic review of imaging findings in 919 patients. A AJR. 2020;215:87-93. doi: [10.2214/AJR.20.23034](https://doi.org/10.2214/AJR.20.23034)
- Richardson MJ, Vergara SSC, Salcedo BJJ, Ruiz LCA, Cabarcas HC. Hallazgos imagenológicos y correlación con la escala de gravedad de la COVID-19. Rev Colomb Radiol. 2020;31(1):5269-5276.
- Pan F, Ye T, Sun P, Gui S, Liang B, Li L, et al. Time course of lung changes at chest CT during Recovery from Coronavirus Disease 2019 (COVID-19). Radiology. 2020;295:715-721. Available in: <https://doi.org/10.1148/radiol.2020200370>
- Soriano Aguadero I, Ezponda Casajús A, Mendoza Ferradas F, Igual Rouilleault A, Paternain Nuin A, Pueyo Villoslada J, Bastarrika G, et al. Hallazgos en la tomografía computarizada de tórax en las fases evolutivas de la infección por SARS-CoV-2. Radiología. 2021;63(3):218-227. Available in: <https://doi.org/10.1016/j.rx.2021.02.004>

Conflict of interests: the authors of this study declare that they have no conflict of interests.