



Airway management in a patient with necrotizing cervical fascitis

Manejo de la vía aérea en un paciente con fascitis necrosante cervical

David Josué Martínez-Sánchez,* Luis Iván Waldo-Hernández,*
Paola Palomares-Capetillo,* Juan Carlos Vázquez-Minero*

*Instituto Nacional de Enfermedades Respiratorias Ismael Cosío Villegas. Mexico City, Mexico.

ABSTRACT. Necrotizing fasciitis is an aggressive skin and soft tissue infection that can rapidly spread through the perifascial planes. It has a high morbidity and mortality and requires aggressive surgical treatment initially to reduce associated morbidity and mortality. The case of a 53-year-old male with a history of diabetes mellitus II who presents a cervical abscess after a tonsillectomy, it evolves to cervical and thoracic fasciitis, drainage of the abscess and open tracheostomy are performed in another hospital. He came to our institute with a dehiscent wound, discharge of purulent material, and air leakage from the tracheostomy site. During the procedure, a 4 cm orifice is identified on the anterior wall of the trachea, debridement and placement of negative pressure therapy is performed. Subsequently, a flap is mobilized over the tracheal orifice, and a Montgomery cannula is placed to close the cervical wound. Control bronchoscopy shows a good tracheal lumen, without stenosis or air leak. It is important in a patient with necrotizing fasciitis to have aggressive surgical treatment initially, taking care of the following principles: adequate drainage of all collections, and debridement of all necrotic tissue and taking care not to contaminate adjacent structures.

Keywords: trachea, fasciitis, Montgomery.

INTRODUCTION

Necrotizing fasciitis is a severe infection of the skin and soft tissues, which causes tissue necrosis and can spread rapidly through the fascial planes.¹ The incidence of this infection varies according to reports from different regions, being more frequent in developing countries, the incidence can be up to 1 in 100,000.¹ It is usually a polymicrobial infection,

RESUMEN. La fascitis necrosante es una infección de piel y tejidos blandos agresiva que rápidamente puede extenderse por los planos perifasciales. Tiene alta morbimortalidad y requiere tratamiento quirúrgico agresivo de forma inicial para disminuir la morbimortalidad asociada. Se expone el caso de un masculino de 53 años con antecedente de diabetes mellitus II, que presentó un absceso cervical posterior a una amigdalectomía, evolucionó hasta presentar fascitis cervical y torácica. En otro hospital se le realizó drenaje del absceso y traqueostomía abierta. Acude al instituto con herida dehiscente, salida de material purulento y fuga aérea por sitio de traqueostomía. Durante el procedimiento se identificó orificio en cara anterior de la tráquea de 4 cm, se le realizó desbridamiento y colocación de terapia de presión negativa. Después se movilizó un colgajo sobre orificio traqueal y se colocó cánula de Montgomery para cierre de herida cervical. La broncoscopia de control mostró buena luz traqueal, sin estenosis o fuga aérea. En el paciente con fascitis necrosante es importante un tratamiento quirúrgico agresivo de forma inicial, preservando los siguientes principios: drenaje adecuado de todas las colecciones y desbridamiento de todo el tejido necrótico cuidando no contaminar estructuras adyacentes.

Palabras clave: tráquea, fascitis, Montgomery.

which makes adequate antibiotic treatment difficult, in addition to the fact that it spreads rapidly through the tissues. Symptoms are very varied and are related to the affected area and the patient's septic process.

The fundamental pillar of treatment is surgical drainage and debridement, which should always be complemented by adequate resuscitation of the patient and coverage with broad-spectrum antibiotics.² Cervical infection commonly

Correspondence:

Dr. David Josué Martínez-Sánchez

Instituto Nacional de Enfermedades Respiratorias Ismael Cosío Villegas. Mexico City, Mexico.

E-mail: davidmtz10@gmail.com

Received: VI-21-2023; accepted: IX-27-2023.

How to cite: Martínez-Sánchez DJ, Waldo-Hernández LI, Palomares-Capetillo P, Vázquez-Minero JC. Airway management in a patient with necrotizing cervical fascitis. *Neumol Cir Torax*. 2023; 82 (1): 46-48. <https://dx.doi.org/10.35366/114230>

caused by an odontogenic process carries a high morbidity due to the structures present such as large vessels, digestive tract and airway, in addition to the risk of extension to the mediastinum. Therefore, an adequate initial management, preserving these structures, is fundamental to improve the morbimortality of these patients.³

CASE PRESENTATION

Male, 53 years old, with diabetes mellitus II with treatment, adequate controls and a smoking rate of 12 packs/year. He refers that approximately 10 days before his admission to the Instituto Nacional de Enfermedades Respiratorias Ismael Cosío Villegas, Mexico City, he underwent tonsillectomy which was complicated by a peritonsillar abscess and evolved with cervical and superficial thoracic fasciitis. Abscess drainage was performed with submandibular and cervical approach, placing tracheostomy cannula to ensure airway. She came to our institute presenting wound dehiscence, purulent material leakage, erythema in adjacent tissues and area leakage through the tracheostomy site (*Figure 1A*).

The wound was debrided and washed, a 4 cm hole was identified in the anterior face of the trachea (*Figure 1B*) and abundant purulent material. It was decided to replace the tracheostomy cannula and negative pressure therapy (*Figure 1C*). Subsequently, three reexchanges were performed, partially closing the wounds. To ensure and achieve closure of the trachea while maintaining an adequate lumen, it was decided to place Montgomery cannula and mobilize on the same sternocleidomastoid flap, achieving total closure of the wound. Then, on an ambulatory basis, the patient was decannulated and revision bronchoscopy was performed, observing an adequate tracheal lumen, with no evidence of fistula or air leak (*Figure 2*).

DISCUSSION

Necrotizing fasciitis, as previously mentioned, presents high morbimortality and is associated with a large number of

complications. Treatment should be timely and aggressive, taking into account the following points: broad-spectrum antibiotic therapy, aggressive surgical debridement in the first 24 hours, adequate airway management and constant re-evaluation of the patient.³

In the past, it was believed that performing a tracheostomy in patients with significant cervical infection was the ideal management to secure the airway and adequately ventilate patients; however, this procedure increases morbidity and presents long-term complications. The infectious process could more easily spread to the mediastinum and poor tracheostomy cannula placement can lead to long-term stenosis.⁴ Today, with the development and availability of technology, video laryngoscopy or bronchoscopy can be used to assist in intubation and preserve tracheal integrity.

Many times, due to the extent of the infectious process and tissue necrosis, extensive debridement is necessary, resulting in large defects of the skin and underlying tissues. Multiple articles have compared in-hospital stay, number of re-interventions and wound evolution using simple cures versus negative pressure therapy, favoring the latter.⁵ Therefore, its use is recommended to improve tissue healing and allow early wound closure.

Likewise, when there is a large lesion or defect in the airway, either secondary to an infectious process or as a complication of a procedure, it is important to be able to reconstruct and maintain its integrity to ensure adequate ventilation and improve patient morbidity. In this case it was decided to use a Montgomery cannula, which is normally used for tracheal stenosis not candidates for surgical treatment; nevertheless, due to its characteristics, it allowed to ensure the patient's ventilation and phonation, as well as to provide adequate support to mobilize a flap and allow granulation and closure.^{6,7}

CONCLUSIONS

It is important to timely diagnose a soft tissue infection in the cervical region and to offer adequate treatment from

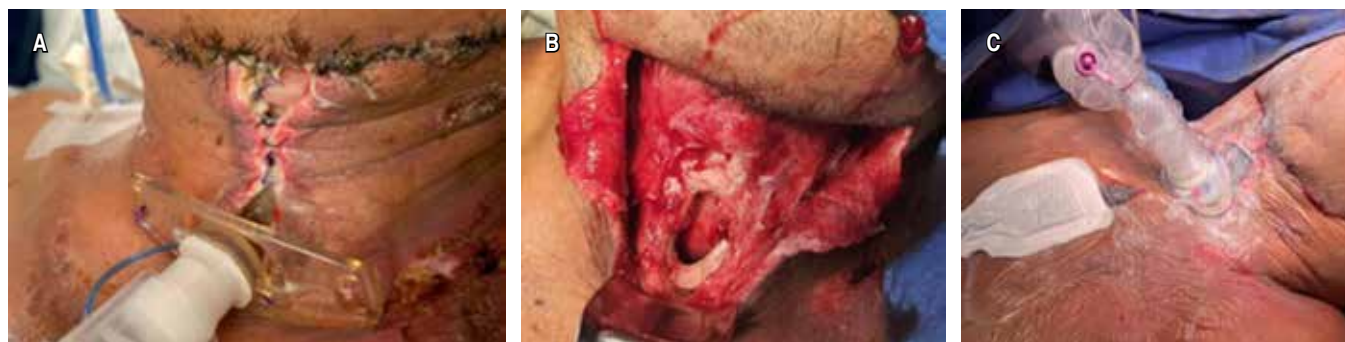

Figure 1: A) Dehiscent cervical wound with purulent material. B) Orifice in the anterior face of the trachea of 4 cm. C) Result after the first intervention.

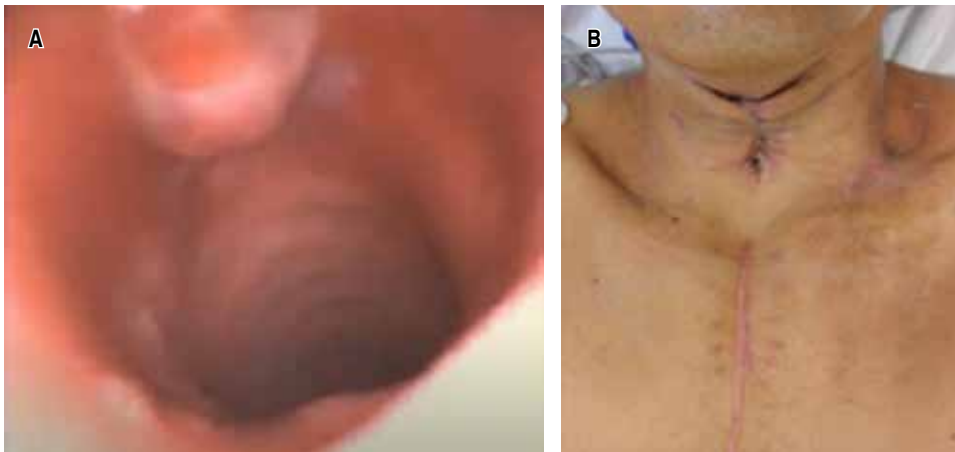

**Figure 2:**

A) Revision bronchoscopy, scarce granulation tissue in anterior face without stenosis. **B)** Review in the office, adequate closure of all wounds is observed.

the first intervention. This will give the patient the best opportunity to reduce the number of re-interventions, reduce the morbidity associated with the condition and the procedure, and facilitate the resolution of the septic process. In the absence of the equipment or expertise to manage these cases, it is important to consult or refer to the appropriate service or institution. As stated in the literature, and in this case, the use of negative pressure therapy is essential for the treatment of these wounds, the integrity of the trachea should be preserved whenever possible.⁸ Providing timely comprehensive management and using all available resources can reduce the morbidity and mortality associated with this condition.^{7,9,10}

REFERENCES

- Wallace HA, Perera TB. Necrotizing fasciitis [Updated 2023 Feb 21]. In: StatPearls [Internet]. Treasure Island (FL): StatPearls Publishing; 2023.
- Hua J, Friedlander P. Cervical necrotizing fasciitis, diagnosis and treatment of a rare life-threatening infection. *Ear Nose Throat J*. 2023;102(3):NP109-NP113. doi: 10.1177/0145561321991341.
- Ferzli G, Sukato DC, Mourad M, Kadakia S, Gordin EA, Ducic Y. Aggressive necrotizing fasciitis of the head and neck resulting in massive defects. *Ear Nose Throat J*. 2019;98(4):197-200. doi: 10.1177/0145561319839789.
- Chen SJ, Ji N, Chen YX, Zhao SJ, Xiao JR, Lin XM, et al. Management and maintenance of the airway in cervical necrotising fasciitis: a retrospective analysis of 15 cases. *Br J Oral Maxillofac Surg*. 2015;53(7):642-646. doi: 10.1016/j.bjoms.2015.04.017.
- Chen SJ, Chen YX, Xiao JR, Wei XZ, Chen SM, Jiang WZ. Negative pressure wound therapy in necrotizing fasciitis of the head and neck. *J Oral Maxillofac Surg*. 2019;77(1):87-92. doi: 10.1016/j.joms.2018.08.016.
- Huang H, Chen C, Bedi H, Bai C, Li Q, Hohenforst-Schmidt W, et al. Innovative use of a Montgomery cannula in the bronchoscopic management of tracheal stenosis and failed tracheostomy decannulation. *Respir Med Case Rep*. 2017;22:130-132. doi: 10.1016/j.rmcr.2017.07.014.
- Morales GJ, Téllez BJL, González CLF, Hernández CJA, Munguía CDA. Reforzamiento del tubo en T de Montgomery para tratamiento de la estenosis laringotraqueal compleja. *Rev Inst Nal Enf Resp Mex*. 2007;20(3):222-226.
- Vázquez-Minero JC, Morales-Gómez J, Guzmán-de Alba E, Álvarez-Álvarez S, Trueba-Lozano D, Cervantes-Silva Y, et al. Trauma traqueal penetrante. Recomendaciones para su manejo. A propósito de un caso. *Neumol Cir Torax*. 2018;77(4):286-292.
- Villalba-Caloca J, Téllez-Becerra JL, Morales-Gómez J, Molina-Barrera EA, López-Flores D. Tratamiento quirúrgico de la fístula traqueoesofágica no maligna. *Gac Méd Méx*. 1998;134(4):397-405.
- Carrasco RCA, Vinitzky BI, Bolaños MFV, Zúñiga GZD, Martínez NG, Vélez PJA. Mediastinitis necrotizante descendente de origen dental: revisión de la literatura y presentación de un caso. *Rev ADM*. 2020;77(6):329-336. doi: 10.35366/97623.

Conflict of interests: the authors declare that they have no conflict of interests.